Caso 2

Paziente di 52 anni ♀

Esegue eco color-doppler dei TSA per ipercolesterolemia

Riscontro incidentale di formazione laterocervicale destra
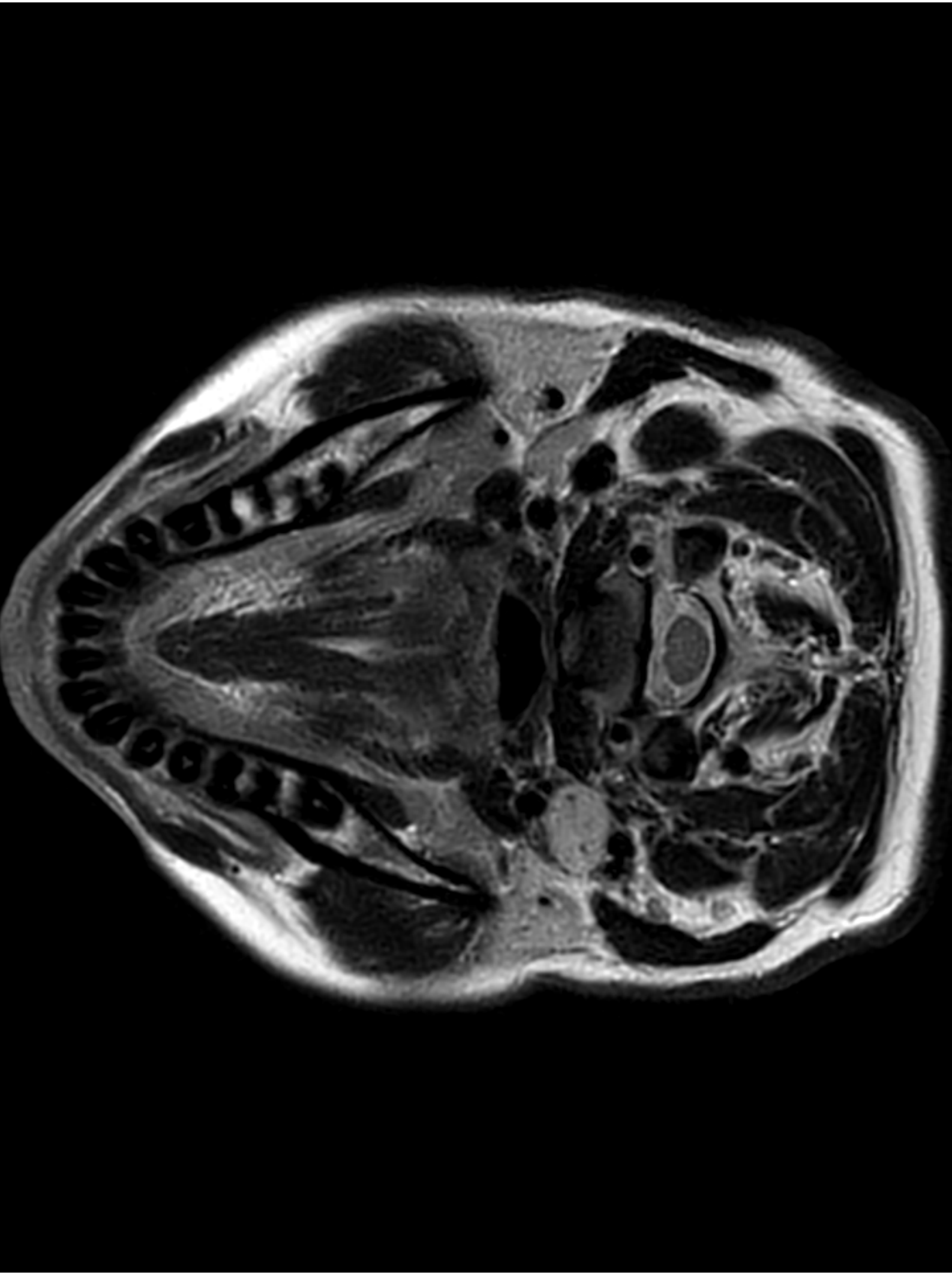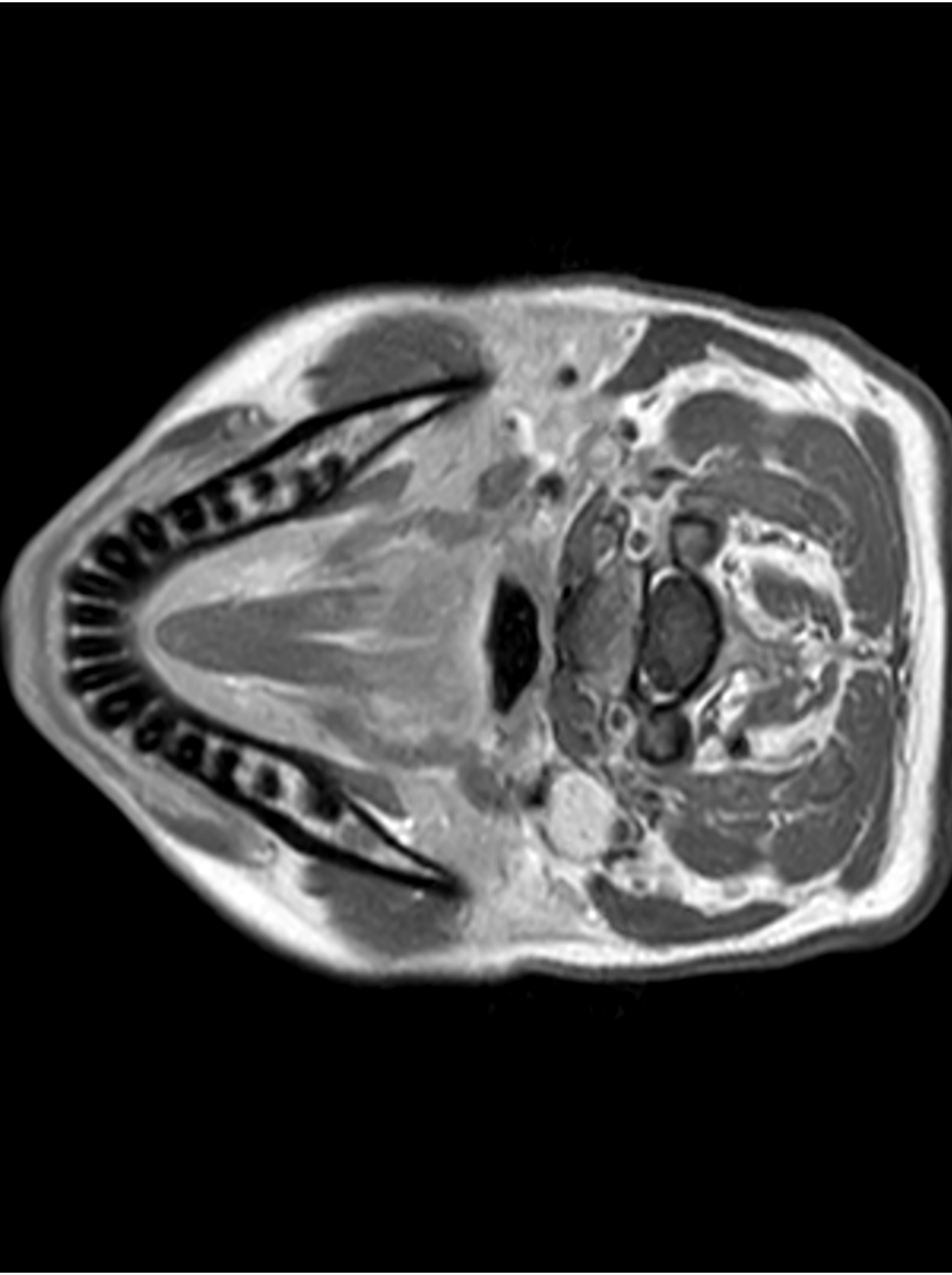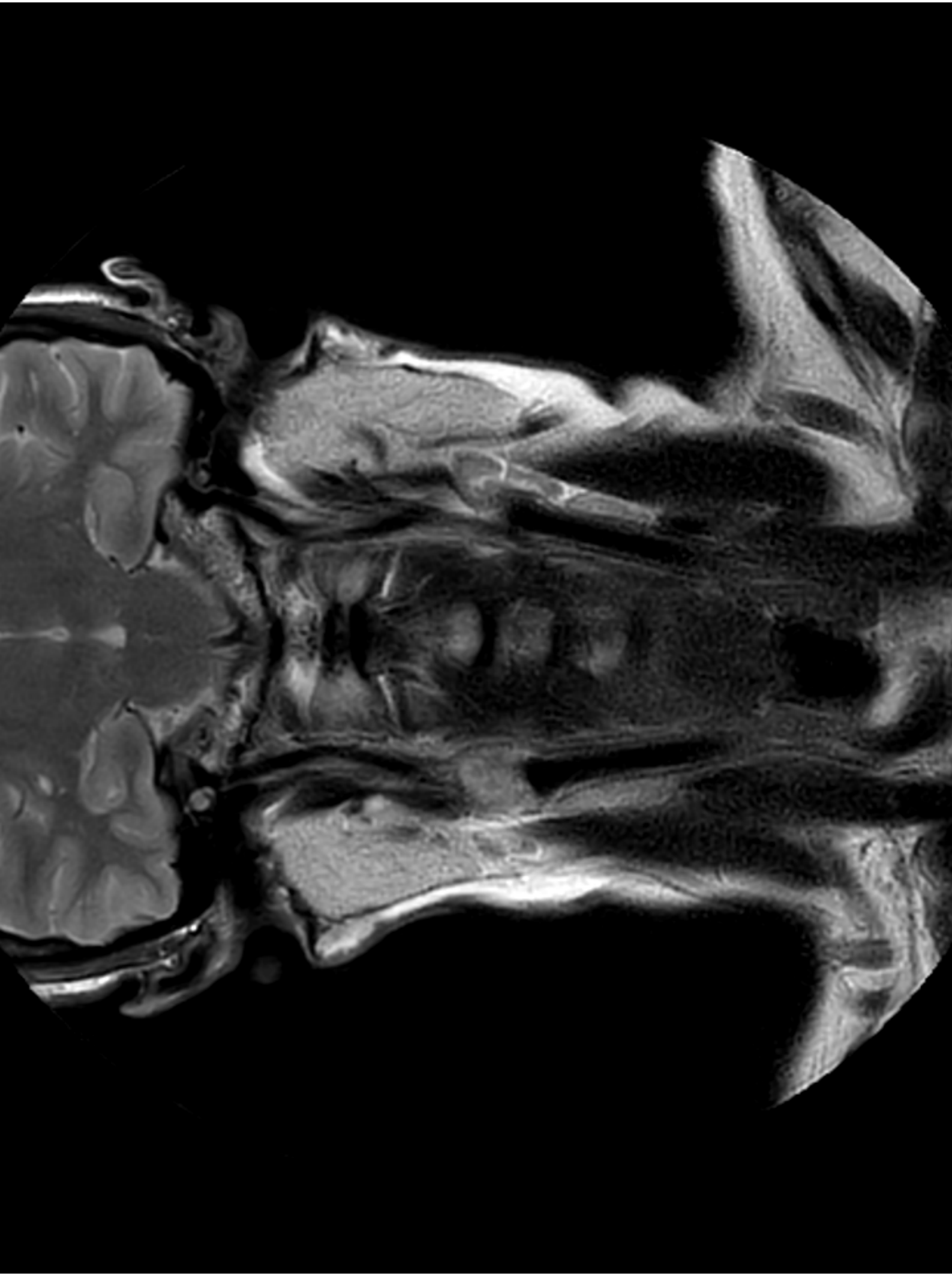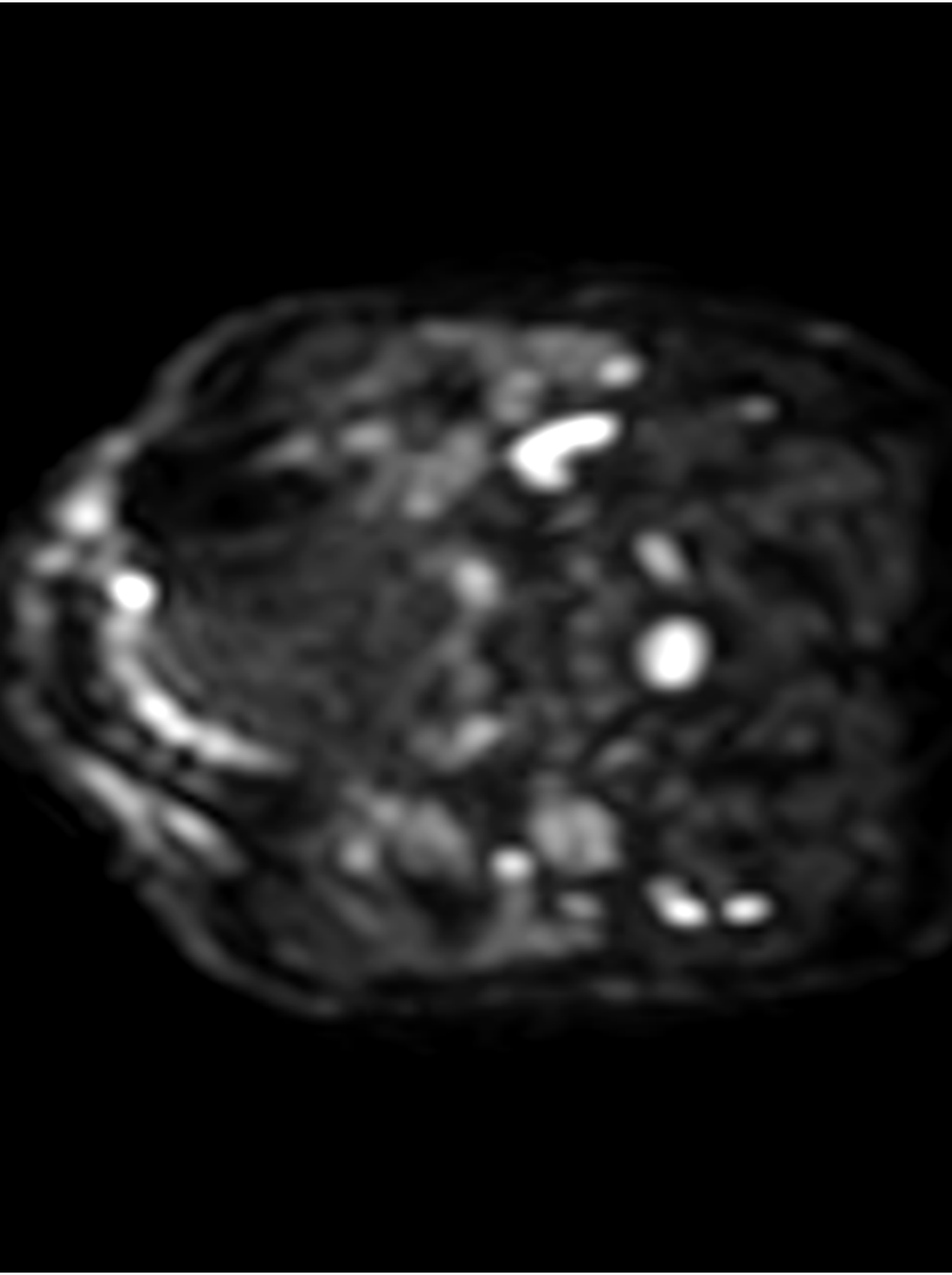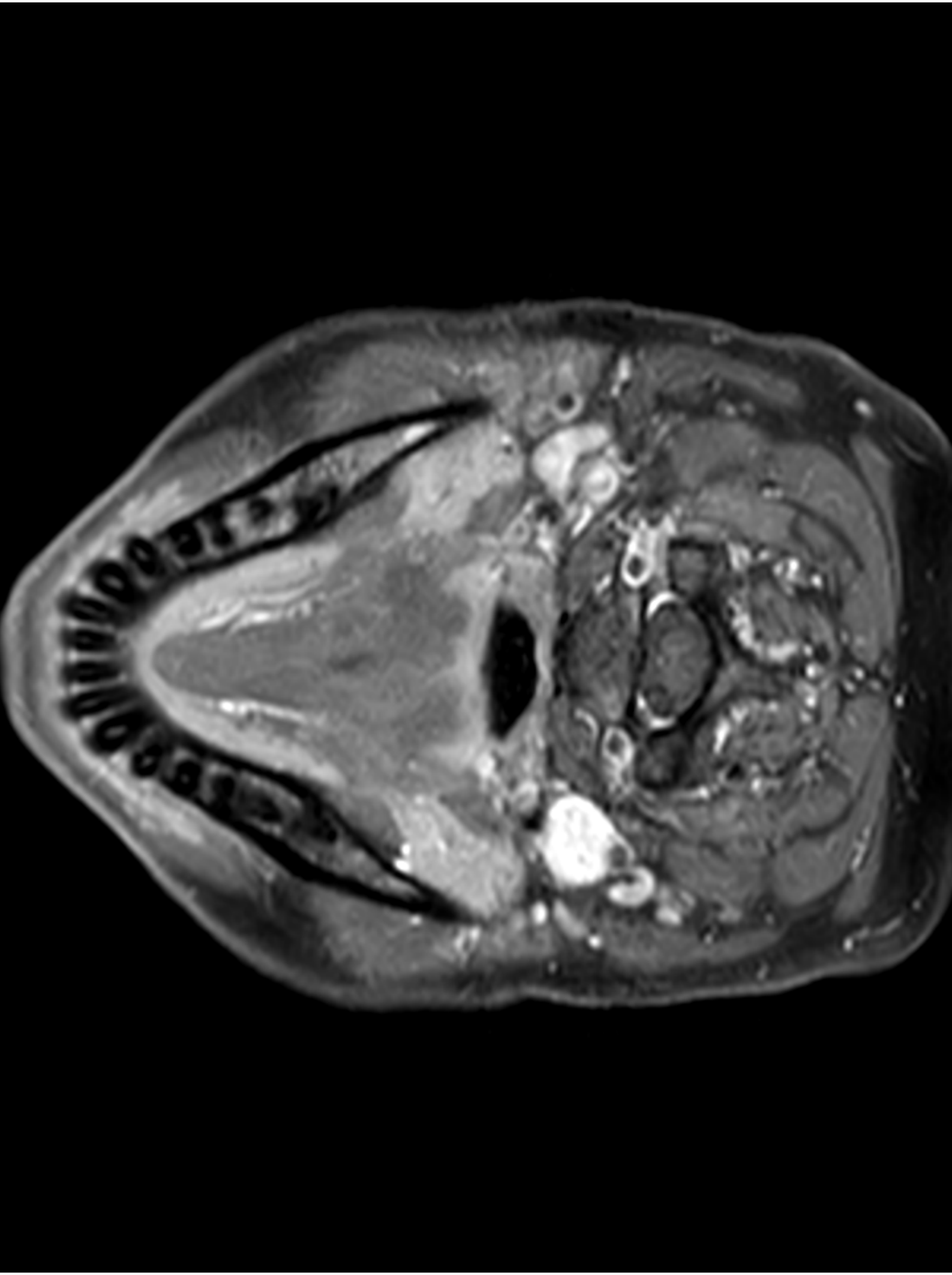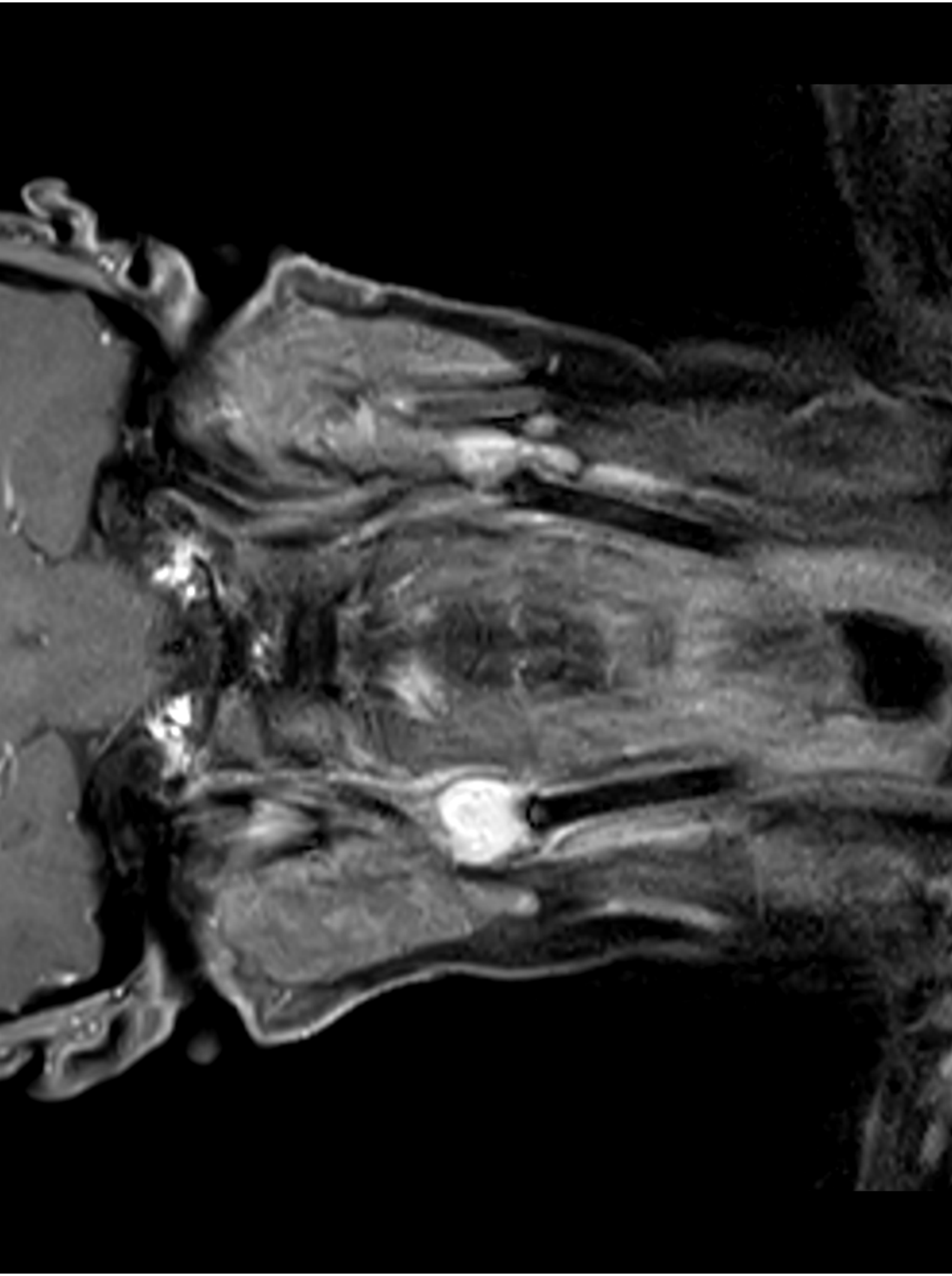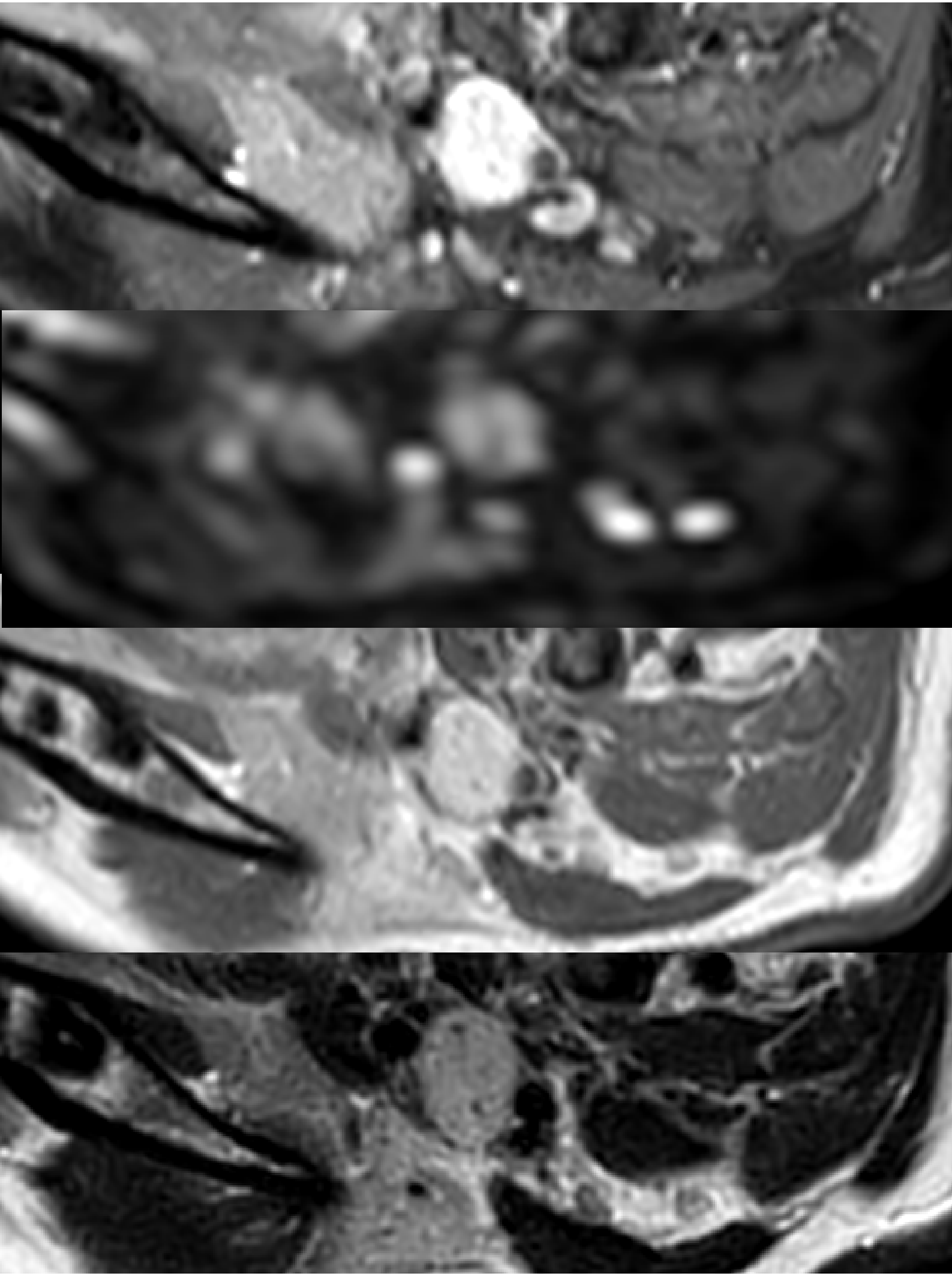
Formazione laterocervicale ipoecogena di 15mm
Viene indicato approfondimento diagnostico RM con m.d.c.